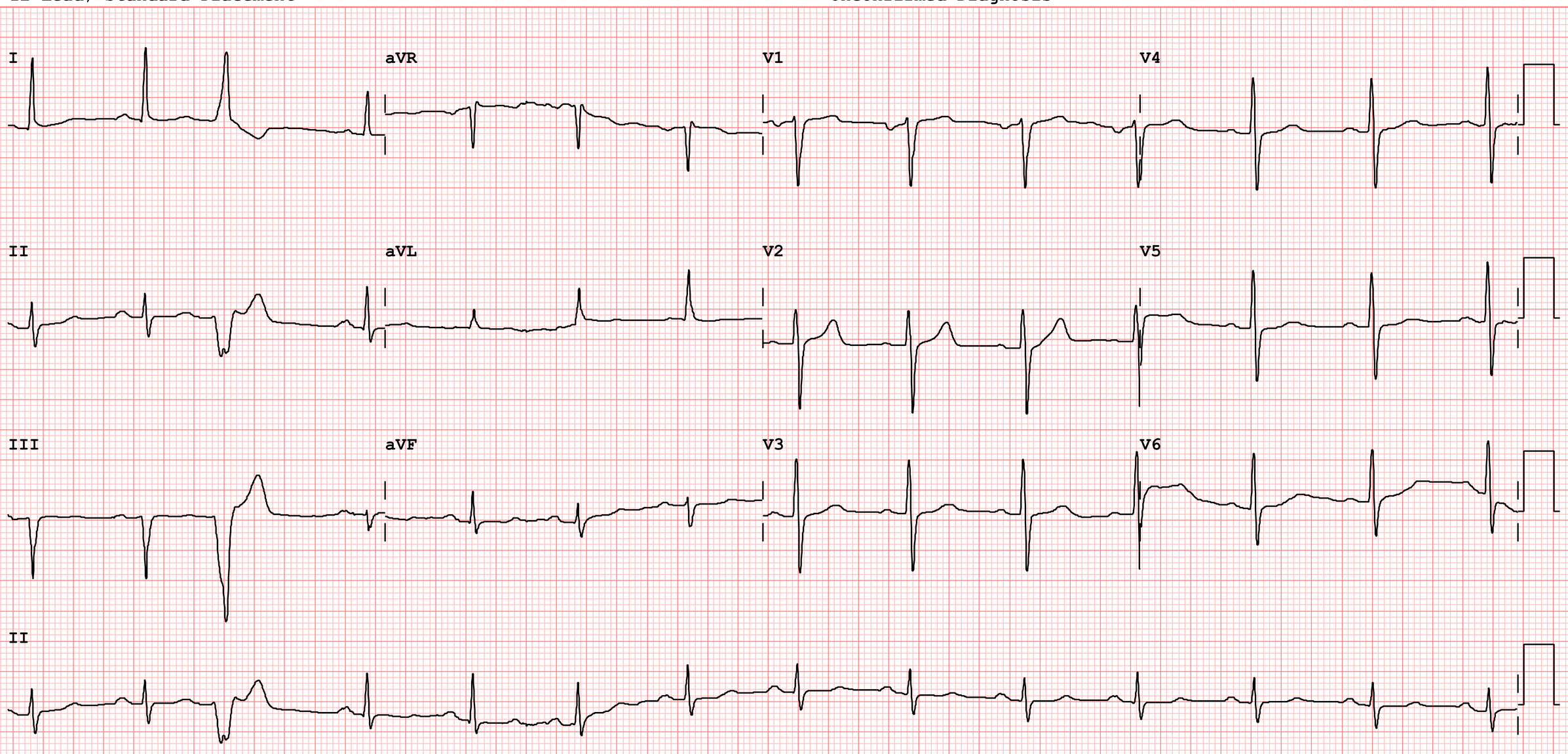
BHARATH BUSJHAN 13/06/2024 12:22:33

63 Years Male SRINIVASA HEART CENTRE,HNK,WGL.

Rate	80	. SINUS RHYTHM	normal P axis, V-rate 50- 99
RR	750	. VENTRICULAR PREMATURE COMPLEX	V complex w/ short R-R interval
PR	165	. PROBABLE LEFT ATRIAL ENLARGEMENT	P >50mS, <-0.10mV V1
QRSD	92	. INFERIOR INFARCT, OLD	Q >35mS, II III aVF
QT	407	. BASELINE WANDER IN LEAD(S) V2,V5,V6	
QTcB	470		
QTcF	448		
--AXIS--			
P	42		
QRS	-30		
T	37		

- ABNORMAL ECG -

12 Lead; Standard Placement Unconfirmed Diagnosis



Device: Speed: 25 mm/sec Limb: 10 mm/mV Chest: 10.0 mm/mV F 60~ 0.15-150 Hz 100B CL P?